ORIGINAL ARTICLE

Clin Endosc 2023;56:490-498 https://doi.org/10.5946/ce.2022.130 pISSN: 2234-2400 • eISSN: 2234-2443

Open Access



Safety and feasibility of opening window fistulotomy as a new precutting technique for primary biliary access in endoscopic retrograde cholangiopancreatography

Yasuhiro Kuraishi, Kazuo Hara, Shin Haba, Takamichi Kuwahara, Nozomi Okuno, Takafumi Yanaidani, Sho Ishikawa, Tsukasa Yasuda, Masanori Yamada, Nobumasa Mizuno

Department of Gastroenterology, Aichi Cancer Center Hospital, Nagoya, Japan

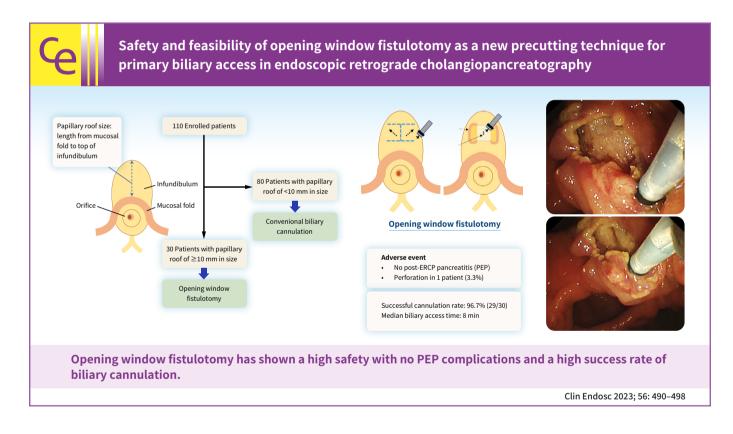

Received: April 15, 2022 Revised: May 26, 2022 Accepted: June 30, 2022

Correspondence: Kazuo Hara

Department of Gastroenterology, Aichi Cancer Center Hospital, 1-1 Kanokoden, Chikusaku, Nagoya, Aichi 464-0021, Japan

E-mail: khara@aichi-cc.jp

© This is an Open Access article distributed under the terms of the Creative Commons Attribution Non-Commercial License (http://creativecommons.org/licenses/by-nc/4.0/) which permits unrestricted non-commercial use, distribution, and reproduction in any medium, provided the original work is properly cited. **Background/Aims:** Post-endoscopic retrograde cholangiopancreatography pancreatitis (PEP) is the most common and serious complication of endoscopic retrograde cholangiopancreatography. To prevent this event, a unique precutting method, termed opening window fistulotomy, was performed in patients with a large infundibulum as the primary procedure for biliary cannulation, whereby a suprapapillary laid-down H-shaped incision was made without touching the orifice. This study aimed to assess the safety and feasibility of this novel technique.

Methods: One hundred and ten patients were prospectively enrolled in this study. Patients with a papillary roof size ≥ 10 mm underwent opening window fistulotomy for primary biliary access. In addition, the incidence of complications and success rate of biliary cannulation were evaluated.

Results: The median size of the papillary roof was 6 mm (range, 3–20 mm). Opening window fistulotomy was performed in 30 patients (27.3%), none of whom displayed PEP. Duodenal perforation was recorded in one patient (3.3%), which was resolved by conservative treatment. The cannulation rate was high (96.7%, 29/30 patients). The median duration of biliary access was 8 minutes (range, 3–15 minutes).

Conclusions: Opening window fistulotomy demonstrated its feasibility for primary biliary access by achieving great safety with no PEP complications and a high success rate for biliary cannulation.

Keywords: Biliary cannulation; Endoscopic retrograde cholangiopancreatography; Needle knife fistulotomy; Post-endoscopic retrograde cholangiopancreatography pancreatitis; Precut

INTRODUCTION

Endoscopic retrograde cholangiopancreatography (ERCP) is a widely performed procedure for diagnosing and treating pancreaticobiliary disease. During ERCP-related procedures, selective biliary cannulation is an elementary and first-step technique for subsequent procedures such as stone removal and stenting. However, it is not always possible to accomplish standard biliary cannulation through the orifice of the major papilla; transpapillary biliary cannulation has been reported to fail in 5% to 15% of cases despite recent improvements in ERCP methods.¹⁻⁴ Post-ERCP pancreatitis (PEP) is the most common and serious complication associated with the procedure, occurring at an incidence of 2% to 10%. Frequent attempts at papilla cannulation and precutting are the main risk factors for PEP.⁵⁻¹² Precutting is an alternative technique for accessing the common bile duct (CBD) when standard biliary cannulation is not possible. Being a reported risk factor for PEP and other adverse events, cannulation using this method is considered a last resort by expert endoscopists. It has recently been postulated that early transition from standard transpapillary cannulation to a precutting technique can reduce the incidence of PEP¹³⁻¹⁵ since the repeated failed attempts at cannulation (before switching to precutting) may be primarily involved in PEP onset. Needle-knife fistulotomy (NKF), one of the precutting methods of making an incision from the papilla roof without touching the orifice, performed as an initial procedure for biliary access, has reduced the risk of complicating PEP.¹⁶⁻¹⁹ Hence, a primary or

early precutting strategy may be effective for preventing PEP, but the safety and efficacy of these approaches have not been fully elucidated.

Transpapillary cannulation in patients with a large and extended infundibulum is empirically challenging. For such cases, we have recently tested a unique NKF method, termed opening window fistulotomy, as a primary procedure for biliary access in which a suprapapillary laid-down H-shaped incision is made without touching the orifice. This technique allows for detailed observation of the duodenal submucosa in a wider field of view owing to the large incision surface, enabling a suprapapillary incision at an appropriate site to open the bile duct ostium.

Herein, we aimed to prospectively clarify the safety and feasibility of our unique precutting method, i.e., NKF with the opening window method, as an initial procedure for biliary cannulation.

METHODS

Patients

Patients aged \geq 20 years who underwent ERCP to treat biliary tract disease were included in this study. Patients were excluded from the analysis according to the following criteria: previous sphincterotomy, prior gastric surgery such as Billroth II and Roux-en-Y reconstruction, duodenal stenosis, ampullary cancer, the requirement of a pancreatogram, and refusal or inability to provide informed consent. In addition, patients needing urgent ERCP-related procedures, such as acute cholangitis, and

those deemed unsuitable for participation in this study due to their general condition were also excluded.

The primary outcome of this investigation was to evaluate the incidence of ERCP-related complications, especially PEP, in patients who underwent opening window fistulotomy as the primary means of biliary access. The secondary outcome was to assess the success rate of biliary cannulation using the new technique. The time from the initial attempt at biliary cannulation or the start of precutting until successful biliary access was recorded for each patient. ERCP-related adverse events were defined according to consensus criteria.²⁰ PEP was defined as an elevation in serum amylase level at least three times the normal level on the day following ERCP accompanied by new-onset abdominal pain. Asymptomatic hyperamylasemia was defined as an increase in serum amylase level at least three times the normal level, without abdominal pain. Bleeding was identified using clinical signs such as hematemesis, melena, a decrease in hemoglobin concentration of more than 2 g/dL, and continuous blood oozing during the ERCP procedure requiring hemostasis. Perforation was recorded as the detection of luminal contents outside the duodenum or leakage of contrast or retroperitoneal air during the procedure. Cholangitis was diagnosed based on clinical evidence of infection (fever, leukocytosis, or abdominal pain) in patients with elevated serum biochemical liver test results.

This study primarily evaluated the safety of opening window fistulotomies. The sample size was set to 30 by applying the stopping rule, which was determined by considering the number of cases that could be registered at our institution. First, five patients were registered in this study and received the new technique. The trial was terminated when severe adverse events occurred in two or more cases. Next, five patients were included to bring the total study number to ten. Similarly, the trial was discontinued if two or more of the ten cases were complicated with severe adverse events. Thereafter, if the number of severe adverse events was one or fewer of the ten cases, an additional 20 cases were registered in the study.

ERCP procedures

In the prone position, the patients underwent ERCP using a standard duodenoscope (TJF-260V or TJF-Q290V; Olympus Optical Co., Ltd.). Before ERCP commencement, patients were administered intravenous midazolam and pethidine for sedation and intravenous hyoscine butyl bromide for duodenal relaxation. Routine prophylactic administration of a non-steroidal anti-inflammatory drug suppository for PEP prevention

was not performed in this study. Carbon dioxide insufflation is regularly performed during ERCP.

We carefully evaluated the major papilla by assessing the length of the papillary roof from the mucosal fold to the top edge of the infundibulum using a catheter. If the papillary roof length was ≥ 10 mm, opening window fistulotomy was performed as the initial procedure for biliary access using a needle-knife papillotome (Splash M knife; Pentax). A VIO 300D (ERBE Elektromedizin) was employed as the electrical cutting generator in ENDO CUT I mode, effect 2, cut duration 2, cut interval 2, and 60 W. Standard wire-assisted biliary cannulation was performed if the length of the papillary roof was <10 mm. CBD cannulation was performed using a sphincterotome (Correctome; Boston Scientific) or triple-lumen cannula (Tandem, Boston Scientific) preloaded with a hydrophilic guidewire (M-through; Asahi Intecc).

Biliary access using the unique precutting technique, termed opening window fistulotomy, was evaluated for feasibility (Fig. 1, Supplementary Video 1). Initially, two parallel incisions were made in the infundibulum perpendicular to the axis of the major duodenal papilla while avoiding contact with the orifice. Subsequently, an incision along the axis of the papilla was created to connect the two parallel incisions, and a laid-down H-shaped incision line was made. After these initial cuttings, the incision surface was opened like a window by elevating the right and left mucosal flaps. The submucosa and sphincter of Oddi were observed in a wider field of view because of the large incision surface, thus allowing a suprapapillary incision at an appropriate site to open the bile duct ostium. An additional incision along the axis of the papilla was slowly made and stopped when bile juice or pinkish or whitish bile duct mucosa was visible. Afterward, selective biliary cannulation through the fistula was performed using the wire-guided technique. After successful biliary cannulation, extended endoscopic sphincterotomy or endoscopic papillary balloon dilation through the fistulotomy site was performed according to the respective ERCP-related procedures such as stone removal and stenting.

After the procedure, the patients were observed carefully with close attention to the appearance of abdominal symptoms. Laboratory examinations were performed the following day to check for procedure-related complications. When abdominal symptoms or abnormal laboratory findings were found, inspection by computed tomography or ultrasonography, along with appropriate treatment, was performed.

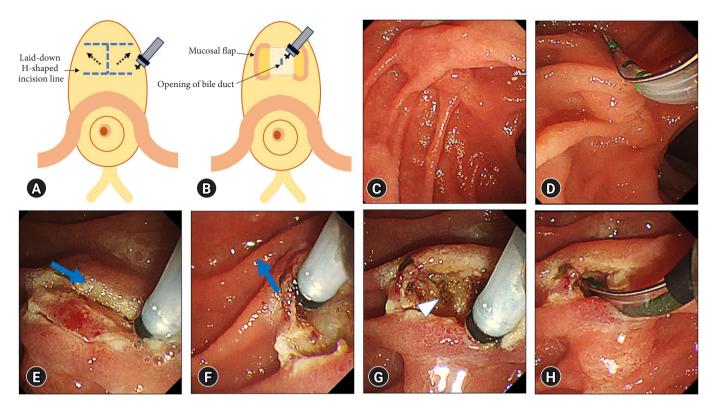

Fig. 1. Needle-knife fistulotomy with the opening window method. (A, B) Schema of this technique. (A) Incision direction. A laid-down H-shaped incision line is made. (B) Opening of a bile duct-like window by elevating the right and left mucosal flaps and puncturing the Oddi sphincter muscle. (C) Observation of the major papilla. (D) The length of the papillary roof, from the mucosal fold to the top edge of the infundibulum, is measured using a catheter. (E) Two parallel incisions on the infundibulum are made perpendicularly to the axis of the major papilla. The arrow shows incision direction. (F) An incision along the axis of the papilla is created to connect the two parallel incisions. The arrow shows incision direction. (G) An incision to the sphincter of Oddi along the axis of the papilla is made and whitish bile duct mucosa is evident. Arrowhead shows the fistula of the bile duct. (H) Selective biliary cannulation through the fistula was performed using a wire-guided technique.

Statistical analysis

For clinicodemographic patient characteristics, categorical variables were expressed as numbers and percentages, whereas continuous variables were expressed as medians and ranges.

Ethical statements

This prospective study was conducted between December 2017 and October 2020 at the Aichi Cancer Center Hospital to evaluate the safety and feasibility of opening window fistulotomy. The study adhered to the current ethical guidelines of the Declaration of Helsinki and was conducted following the requirements of the Institutional Review Board of the Aichi Cancer Center (approval number: 2017-1-132). Written informed consent was obtained from all participants. This study was registered with the University Hospital Medical Information Network Clinical Trial Registry (ID 000030511).

RESULTS

Baseline patient characteristics

A total of 110 consecutive patients were enrolled in this prospective study until the number of cases of opening window fistulotomy reached 30. The baseline characteristics of the enrolled patients are summarized in Table 1. Of the 110 patients, 57 were male (51.8%), and 53 were female (48.2%). The median age of the patients was 69 years (range, 30–86 years). The median papillary roof size, i.e., the length from the mucosal fold to the top of the infundibulum, was 6 mm (range, 3–20 mm). Patients with a papillary roof size \geq 10 mm and <10 mm were numbered 30 and 80, respectively (Fig. 2). Accordingly, 27% of the 110 patients underwent opening window fistulotomy for primary biliary access. Figure 3 presents representative endoscopic images of the procedure, showing the submucosa and



Table 1. Baseline patient characteristics

1		
Variable	Total patients	Opening window fistulotomy
No. of patients	110	30
Sex (male/female)	57/53	13/17
Age (yr)	69 (30-86)	70 (38–85)
Antiplatelet or anticoagulation medication	10	4
Papillary roof size (mm)	6 (3–20)	13 (10–20)
Indication for ERCP		
Choledocholithiasis	24	9
Malignant stenosis	78	19
Sclerosing cholangitis	5	2
Benign stenosis	2	0
Sphincter of Oddi dysfunction	1	0

Values are presented as number or median (range).

ERCP, endoscopic retrograde cholangiopancreatography.

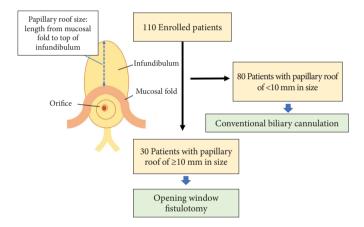

Fig. 2. Flowchart of the selection of the biliary cannulation technique. The papillary roof size was measured as the length from the mucosal fold to the top of the infundibulum. If the size of the papillary roof was ≥ 10 mm, opening window fistulotomy was performed as the initial procedure for biliary access. If not, conventional biliary cannulation was conducted. Thirty and 80 patients had a papillary roof size of ≥ 10 mm and < 10 mm, respectively.

sphincter of the papilla in a wider field of view. Of these, 13 were men (43.3%), and 17 were women (56.7%). The median patient age was 70 years (range, 38–85 years), and the median papillary size was 13 mm (range, 10–20 mm). Antiplatelet or anticoagulant medications were administered to four patients, all of whom temporarily discontinued their regimens for the procedure. The indications for ERCP in the opening window fistulotomy cases were choledocholithiasis (n=9), malignant

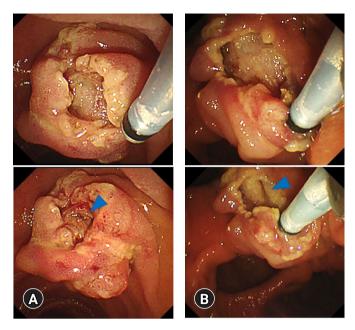

Fig. 3. Endoscopic image of opening window fistulotomy. (A, B) Representative cases of opening window fistulotomy. This technique facilitates the observation of the submucosa and sphincter of the papilla in a wider field of view, providing more definite and safe access to the common bile duct. Arrowheads show the fistula of the bile duct.

stenosis (n=19), and sclerosing cholangitis (n=2). Opening window fistulotomy could be performed in all patients with a papillary roof size \geq 10 mm enrolled in this study. No patient had conditions rendering the procedure impossible, such as papilla inside the duodenal diverticulum and massive tumor invasion into the papilla.

ERCP-related complications

No patient experienced PEP in the fistulotomy cases (Table 2), and asymptomatic hyperamylasemia was not observed. None of the patients exhibited bleeding, cholecystitis, or cholangitis after ERCP. A small amount of bleeding from the incision surface was observed in three patients during NKF. Since the hemorrhage stopped immediately and spontaneously without hemostasis and did not interfere with the ensuing incision or biliary cannulation, these cases were not considered complications according to the above-described criteria. Retroperitoneal duodenal perforation was observed on fluoroscopy in one (3.3%) patient with malignant biliary stenosis, which did not occur during the fistulotomy but rather during the insertion of a procedure device after successful biliary cannulation. A metallic stent was inserted across the papilla for biliary drainage to

Variable	Value
Total number of complications	1 (3.3)
Pancreatitis	0 (0)
Asymptomatic hyperamylasemia	0 (0)
Bleeding	0 (0)
Perforation	1 (3.3)
Cholangitis	0 (0)

Table 2. Endoscopic retrograde cholangiopancreatography-related complications (*n*=30)

Values are presented as number (%).

prevent bile leakage during the same ERCP session. After the procedure, the patient had no abdominal pain, fever, or other signs of peritoneal irritation and was managed conservatively without surgical intervention.

ERCP-related procedures

The ERCP-related procedures used in this study are presented in Table 3. In fistulotomy cases, endoscopic sphincterotomy and endoscopic papillary balloon dilation through the fistulotomy site were performed in 22 (73.3%) and 3 (10.0%) patients, respectively, without any detectable adverse events related to the treatments. Endoscopic biliary stenting was performed in 17 (56.7%) patients, with plastic stents in six patients (20.0%) and metallic stents in 11 patients (36.7%). Peroral cholangioscopy was performed in four patients (13.3%). None of the patients underwent unintended pancreatic duct cannulation or subsequent prophylactic pancreatic stenting.

The rate of successful biliary cannulation was 96.7% (29/30 patients). The median duration of biliary cannulation was eight minutes (range, 3–15 minutes). One patient with obstructive jaundice caused by a gastric cancer with liver metastatic lesion did not achieve biliary access using opening window fistulotomy. Although the fistulotomy method was conducted in the prescribed manner, CBD opening could not be found. During the same session, successful biliary cannulation was performed using an endoscopic ultrasound-guided rendezvous technique. All remaining patients achieved successful biliary access through opening window fistulotomy and underwent their respective ERCP-related procedures through the fistula.

DISCUSSION

In the current study, we prospectively evaluated the safety and feasibility of our unique NKF technique, termed opening

Table 3. Characteristics of endoscopic retrograde cholangiopancreatography-related procedures and successful biliary cannulation rate (n=30)

Variable	Value
Endoscopic sphincterotomy	22 (73.3)
Endoscopic papillary balloon dilation	3 (10.0)
Endoscopic biliary stenting	17 (56.7)
Plastic stent	6 (20.0)
Metallic stent	11 (36.7)
Peroral cholangioscopy	4 (13.3)
Unintended pancreatic duct cannulation	0 (0)
Prophylactic pancreatic stenting	0 (0)
Successful biliary cannulation	29 (96.7)
Duration of biliary cannulation (min)	8 (3–15)

Values are presented as number (%) or median (range).

window fistulotomy, as a primary procedure for biliary access in patients with a long papillary roof ≥ 10 mm. No PEP was recorded, and the technique was successful in virtually all cases. This precutting technique may represent a safe and effective option for providing operators with a wider field of view for biliary access.

Selective biliary cannulation through the major papilla is an essential and prerequisite step in ERCP-related operations; however, it is also the largest hurdle in successfully performing the desired treatment. Without initial biliary access, almost all subsequent ERCP-related procedures are impossible. As the first step, biliary cannulation is one of the procedures most related to adverse events, especially PEP. PEP is a frequent and problematic complication of ERCP-related treatments and is sometimes severe and potentially fatal.

Precutting is a biliary access technique used to overcome difficulties in cannulating the CBD. Various methods for precutting have been reported, including transpancreatic precutting, papillotomy, NKF, and needle-knife precutting over the pancreatic stent.² Of these precutting methods, NKF was conducted and evaluated in this study. In standard NKF, an incision is made along the axis of the papilla oriented at the 11 to 12 o'clock position on the infundibulum. In our NKF method, a wider incision surface can be obtained by adding vertical incisions to the papilla axis. This technique facilitates the observation of the submucosa and sphincter of the papilla by a wider field of view compared with standard NKF, thus providing safer and more reliable access to the CBD. Since opening book fistulotomy enables clear identification of the incision point for biliary access owing to a large incision surface, it may be positioned as a rescue technique when the appropriate incision site to open the bile duct ostium is unknown or uncertain with standard NKF. However, there are concerns regarding the risk of bleeding and perforation due to the additional transverse incisions. In several cases, bleeding from the incision surface was observed during NKF, but these were self-limiting, resolved spontaneously, and did not interfere with the procedure. No patient with bleeding required hemostasis during or after the operation. Similarly, none of the patients suffered perforation caused by the NKF itself, although one case was complicated by perforation during the insertion of another device. In addition, since our NKF method required extra incisions in the papilla to obtain a wide incision surface, there was a disadvantage that patients with a small papillary roof could not be included in this technique. Accordingly, opening window fistulotomy was performed only in patients with a papilla ≥ 10 mm, which accounted for approximately a quarter (27%) of cases.

Precutting has been previously reported to be associated with postoperative PEP onset. However, multiple failed attempts at biliary cannulation and repeated pancreatic duct access have also been found to increase the risk of PEP.⁵⁻¹² Since precutting is positioned as a rescue technique for biliary access and is usually performed after repeated cannulation attempt failures, it is difficult to determine whether the PEP risk is primarily increased by precutting, multiple attempts at cannulation or both. Recently, early transition from standard transpapillary cannulation to precutting was reported to be effective in reducing PEP.¹³⁻¹⁵ In addition, primary precutting without attempting standard cannulation is useful in preventing PEP.¹⁶⁻¹⁹ In a single-arm prospective study, 55 patients with one or more risk factors for PEP received NKF as the initial treatment of biliary cannulation.¹⁸ None of the patients experienced PEP, and the CBD cannulation success rate was 96.4% (53/55 patients). In a randomized control study of 207 patients, the biliary cannulation success rate and the incidence of adverse events were compared between NKF and conventional cannulation methods as primary biliary access.¹⁷ PEP was significantly less frequent in the NKF group than in the conventional cannulation group (0% vs. 9.2%, p<0.001), and the successful cannulation rate was higher in the NKF group (97.9% vs. 89.7%, p=0.005). In contrast, the total mean cannulation time was longer in the NKF group (257 vs. 171 seconds, p=0.004). In the present study, the successful cannulation rate of patients undergoing NKF with the opening window method was 96.7% (29/30 patients), which is comparable to previous reports. However, the median duration for biliary access was 8 minutes, slightly longer than that of previously described techniques. Our method's time for biliary access was presumably longer, as it required a more extensive incision process than the standard NKF. In agreement with earlier studies, none of the patients had PEP complications. In primary NKF, a suprapapillary incision without touching the orifice and subsequent procedures through the fistulotomy site may minimize mechanical and thermal injury to the ampulla and pancreatic duct. No patient received unintended pancreatic duct cannulation, thus mitigating the risk of PEP. Therefore, NKF for primary biliary access may be effective, particularly in patients at a high risk of PEP. Female patients aged <60 years with non-dilated CBD, sphincter of Oddi dysfunction, or a history of pancreatitis are reportedly at high risk of PEP, with an incidence as high as 37%;^{7,9,12,21,22} hence, to prevent PEP development, patients belonging to this category are suggested to undergo NKF for primary biliary access. Difficulty in biliary cannulation is also associated with PEP development,⁷ and transpapillary cannulation in patients with large papillary roofs is empirically challenging. As in the strategy of the current study, patients with a large papillary roof were considered suitable candidates for our technique.

This study has several limitations. Firstly, the study design consisted of a single arm. The 110 enrolled patients were divided into a primary fistulotomy group and a standard biliary cannulation group according to the length of the papillary roof. However, comparative evaluations could not be performed between the groups regarding complication incidence and biliary cannulation success rates. Biliary access through the papilla with a large and extended infundibulum is difficult; therefore, such procedures have a higher incidence of PEP and reduced successful cannulation rate. However, none of the patients receiving NKF experienced PEP, and the successful cannulation rate was comparatively high, suggesting that our biliary access strategy using the opening window fistulotomy technique was safe and feasible. Second, because this study contained a limited sample obtained from a single cancer center, the generalizability of our results is limited. The primary purpose of the current investigation was to evaluate the safety of NKF with opening window fistulotomy, especially with regard to PEP, as preliminary research. A subsequent multicenter, randomized controlled trial is warranted to confirm the effectiveness of this technique.

In conclusion, this prospective study evaluated the safety and effectiveness of opening window fistulotomy as a novel precutting method in patients with a large papillary roof. This new precutting technique displayed high safety with no complications of PEP or other major adverse events and a high success rate of CBD cannulation, indicating good feasibility as a means for primary biliary access. However, larger randomized controlled trials are required to validate our results in clinical settings.

Supplementary Material

Supplementary Video 1. Needle-knife fistulotomy with the opening window method (https://doi.org/10.5946/ce.2022.130.v001). Supplementary materials related to this article can be found online at https://doi.org/10.5946/ce.2022.130.

Conflicts of Interest

The authors have no potential conflicts of interest.

Funding

None.

Author Contributions

Conceptualization: YK, KH, NO; Data curation: YK, SH, TK; Formal analysis: YK; Investigation: YK, KH, SH, TK, NO; Methodology: YK, KH, SH, TK, NM; Resources: YK, TY, SI, TY, MY; Supervision: YK, KH; Writing-original draft: YK; Writing-review & editing: all authors.

ORCID

Yasuhiro Kuraishi Kazuo Hara Shin Haba Takamichi Kuwahara Nozomi Okuno Takafumi Yanaidani Sho Ishikawa Tsukasa Yasuda Masanori Yamada Nobumasa Mizuno https://orcid.org/0000-0003-4238-5714 https://orcid.org/0000-0002-4699-6136 https://orcid.org/0000-0002-7578-5610 https://orcid.org/0000-0001-8348-8926 https://orcid.org/0000-0001-6376-687X https://orcid.org/0000-0003-0621-3982 https://orcid.org/0000-0003-0621-3982 https://orcid.org/0000-0003-3878-6814 https://orcid.org/0000-0001-7101-8249 https://orcid.org/0000-0001-9704-1885

REFERENCES

- Bailey AA, Bourke MJ, Williams SJ, et al. A prospective randomized trial of cannulation technique in ERCP: effects on technical success and post-ERCP pancreatitis. Endoscopy 2008;40:296–301.
- 2. Freeman ML, Guda NM. ERCP cannulation: a review of reported

techniques. Gastrointest Endosc 2005;61:112-125.

- 3. Larkin CJ, Huibregtse K. Precut sphincterotomy: indications, pitfalls, and complications. Curr Gastroenterol Rep 2001;3:147–153.
- 4. Williams EJ, Taylor S, Fairclough P, et al. Are we meeting the standards set for endoscopy?: results of a large-scale prospective survey of endoscopic retrograde cholangio-pancreatograph practice. Gut 2007;56:821–829.
- Cheng CL, Sherman S, Watkins JL, et al. Risk factors for post-ERCP pancreatitis: a prospective multicenter study. Am J Gastroenterol 2006;101:139–147.
- Dumonceau JM, Andriulli A, Elmunzer BJ, et al. Prophylaxis of post-ERCP pancreatitis: European Society of Gastrointestinal Endoscopy (ESGE) guideline: updated June 2014. Endoscopy 2014;46:799–815.
- Freeman ML, DiSario JA, Nelson DB, et al. Risk factors for post-ER-CP pancreatitis: a prospective, multicenter study. Gastrointest Endosc 2001;54:425–434.
- **8.** Loperfido S, Angelini G, Benedetti G, et al. Major early complications from diagnostic and therapeutic ERCP: a prospective multicenter study. Gastrointest Endosc 1998;48:1–10.
- **9.** Masci E, Mariani A, Curioni S, et al. Risk factors for pancreatitis following endoscopic retrograde cholangiopancreatography: a meta-analysis. Endoscopy 2003;35:830–834.
- Masci E, Toti G, Mariani A, et al. Complications of diagnostic and therapeutic ERCP: a prospective multicenter study. Am J Gastroenterol 2001;96:417–423.
- 11. Testoni PA, Mariani A, Giussani A, et al. Risk factors for post-ERCP pancreatitis in high- and low-volume centers and among expert and non-expert operators: a prospective multicenter study. Am J Gastroenterol 2010;105:1753–1761.
- Wang P, Li ZS, Liu F, et al. Risk factors for ERCP-related complications: a prospective multicenter study. Am J Gastroenterol 2009;104:31–40.
- Kaffes AJ, Sriram PV, Rao GV, et al. Early institution of pre-cutting for difficult biliary cannulation: a prospective study comparing conventional vs. a modified technique. Gastrointest Endosc 2005;62:669–674.
- Mariani A, Di Leo M, Giardullo N, et al. Early precut sphincterotomy for difficult biliary access to reduce post-ERCP pancreatitis: a randomized trial. Endoscopy 2016;48:530–535.
- 15. Testoni PA, Giussani A, Vailati C, et al. Precut sphincterotomy, repeated cannulation and post-ERCP pancreatitis in patients with bile duct stone disease. Dig Liver Dis 2011;43:792–796.
- **16.** Choudhary A, Winn J, Siddique S, et al. Effect of precut sphincterotomy on post-endoscopic retrograde cholangiopancreatography

pancreatitis: a systematic review and meta-analysis. World J Gastroenterol 2014;20:4093-4101.

- 17. Jang SI, Kim DU, Cho JH, et al. Primary needle-knife fistulotomy versus conventional cannulation method in a high-risk cohort of post-endoscopic retrograde cholangiopancreatography pancreatitis. Am J Gastroenterol 2020;115:616–624.
- 18. Jin YJ, Jeong S, Lee DH. Utility of needle-knife fistulotomy as an initial method of biliary cannulation to prevent post-ERCP pancreatitis in a highly selected at-risk group: a single-arm prospective feasibility study. Gastrointest Endosc 2016;84:808–813.
- 19. Mavrogiannis C, Liatsos C, Romanos A, et al. Needle-knife fistulo-

tomy versus needle-knife precut papillotomy for the treatment of common bile duct stones. Gastrointest Endosc 1999;50:334–339.

- 20. Cotton PB, Lehman G, Vennes J, et al. Endoscopic sphincterotomy complications and their management: an attempt at consensus. Gastrointest Endosc 1991;37:383–393.
- Freeman ML, Nelson DB, Sherman S, et al. Complications of endoscopic biliary sphincterotomy. N Engl J Med 1996;335:909–918.
- 22. Sherman S, Ruffolo TA, Hawes RH, et al. Complications of endoscopic sphincterotomy: a prospective series with emphasis on the increased risk associated with sphincter of Oddi dysfunction and nondilated bile ducts. Gastroenterology 1991;101:1068–1075.